

**IN THE UNITED STATES AND TRADEMARK OFFICE BEFORE THE TRADE
MARK AND APPEAL BOARD**

SAWATACON LIMITED and
Dr. THOMAS M. SAWA,

Petitioners,

V.

BRACE INTERNATIONAL, INC

Registrant.

76291518
Cancellation No. 92047383

Response to Letter of Suspension

I am in receipt of the Notice of Suspension dated January 25, 2008. It is unfortunate the focus of the suspension is oriented around technicalities rather the actual substance of my application which is the illegal use of my surname to promote unendorsed products. This is virtually tantamount to a type of identity fraud that should not be tolerated in the area of intellectual property, patents and trade-marks because of its grossly misleading aspects.

My second response to the suspension is that my present application is significantly different from my previous application in that it is based on fraud – identity fraud to be exact. My surname is being used without my permission to promote products. This is grossly misleading and unfair in that it misleads the public as to the creating and endorsement of a product. In addition, it is an undisputed fact that I was the original historical inventor of the shoulder brace product in dispute. Please see attached articles confirming this as follows: Journal of Sport Rehabilitation, article dated 1996; and reference in text-book by W. E. Prentice on Athletic Training, eleventh edition page 716 numbers 17 and 47.



02-20-2008

Dated this 11th of February, 2008.


Thomas M. Sawa D.C.F.C.C.S.S. (c)


Sawatacon – Dr. Thomas M. Sawa
- President, C.E.O, Director of Sawatacon

ELEVENTH EDITION



ARNHEIM'S PRINCIPLES OF

Athletic Training

A COMPETENCY-BASED APPROACH

William E. Prentice

Figure 22-31

Protective braces for the shoulder.

A



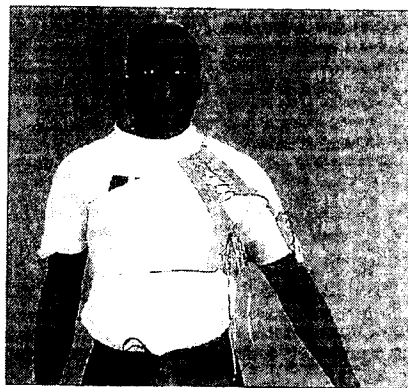

Immobilization after Injury

Rehabilitation programs should be tailored to the individual athlete's needs. A progressive approach should be used for throwers and swimmers. The length of the immobilization period will vary depending on the structures injured, the severity of the injury, and whether the injury is treated conservatively or surgically by the physician. Regardless of the injury, the injured athlete usually begins to exercise isometrically while wearing an immobilization device (Figure 22-31).⁵⁴ For certain injuries, it may be unnecessary to wear a sling or brace at all. Other injuries may require that the brace be worn twenty-four hours a day and removed only for non-biomechanical exercises. Certain injuries may require that a sling be worn only at night or for early strengthening, that a motion-limiting brace be worn during competition only, or that no sling or brace be worn after the first couple of weeks, but that motion at an angle of 90 degrees be limited for a certain number of weeks. Progression of motion and strengthening techniques should be dictated by an understanding of the physiological process of healing and is generally determined by a lack of swelling associated with increased activity.⁵⁵

General Body Conditioning

It is essential for the athlete to maintain a high level of cardiorespiratory endurance throughout the rehabilitation process. For shoulder joint injuries, activities such as running, speed walking, or riding an exercise bike may be used to maintain cardiorespiratory endurance. Because many athletic activities involve some range of motion, engaging in such training for a shoulder injury is more useful than, for example, running for the rehabilitation of an ankle sprain. Athletes engaged in sports that require upper-extremity endurance, such as swimming and throwing, should be encouraged to return to these activities as soon as the activities can be tolerated. Training and conditioning activities may be modified such that the athlete can continue to maintain cardiovascular fitness, flexibility, and neuromuscular control throughout the rest of the body during the period of shoulder rehabilitation. Even though weight bearing is a constant during rehabilitation of the upper extremity, aquatic exercise can still be useful. It can help with both maintaining cardiorespiratory endurance and also strengthening of the shoulder complex.⁵⁵

Shoulder Joint Mobilization

Normal joint arthrokinematics must be maintained for the athlete to regain full-range physiological movement. Mobilization techniques should be used when there is some limitation in motion that can be attributed to tightness of the joint capsule or surrounding ligaments rather than to tightness of the muscular units.¹² Mobilization techniques, including inferior, anterior, and medial humeral

15. Craig E: Fractures of the clavicle. In Rockwood C, Masten E, editors: *The shoulder*, Philadelphia, 1998, Saunders.
16. D'Alessandro DE, Fleischli JE, Connor PM: Superior labral lesions: diagnosis and management, *J Ath Train* 35(3):286, 2000.
- 17. DeCarlo M, Malone K, Gerig B, Hunker M: Evaluation of shoulder instability braces, *J Sport Rehabil* 5(2):143, 1996.
18. Duralde XA: Neurologic injuries in the athlete's shoulder, *J Ath Train* 35(3):316, 2000.
19. Ellenbecker TS, Davies GJ: The application of isokinetics in testing and rehabilitation of the shoulder complex, *J Ath Train* 35(3):338, 2000.
20. Ellenbecker TS, Marsolino AJ: Glenohumeral joint range of motion and rotator cuff strength following arthroscopic anterior stabilization with thermal capsulorrhaphy, *J Orthop Sport Phys Ther* 29(3):160, 1999.
21. Floyd R, Behrman K, Walters S: Innovative tools for shoulder rehabilitation, *Acute Therapy Today* 4(4):47, 1999.
22. Greenfield B, Carlin P, Coats P: Posture in patients with shoulder adverse injuries and healthy individuals, *J Orthop Sports Phys Ther* 23(4):287, 1995.
23. Hsuan S: Principles and techniques of open kinetic chain rehabilitation of upper extremity, *J Sport Rehabil* 3(4):319, 1994.
24. Jorgensen J, Wilkney S, Harner C: Nonoperative treatment of rotator cuff injuries in throwing athletes, *J Sport Rehabil* 1(3):197, 1992.
25. Jorgensen J, Wilkney S: Evaluation of impingement syndromes in the overhead-throwing athlete, *J Ath Train* 35(3):293, 2000.
26. Nares S: Thoracic outlet syndrome. In Hershman E, editor: *Clinics in sports medicine*, Philadelphia, 1990, Saunders.
27. Nares S: The role of the scapula in athletic shoulder function, *Am J Sports Med* 26(2):325, 1998.
28. Nares S: Shoulder rehabilitation: principles and practice, *Med Sci Sport Exerc* 30(4 suppl):S40, 1998.
29. Nares S: Shoulder function in patients with unoperated anterior shoulder instability, *Am J Sports Med* 19(5):469, 1992.
30. Nares S, Murrel L: Labral tears: diagnosis, treatment and rehabilitation, *Athletic Therapy Today* 4(4):18, 1999.
31. Masten E, Arnitz C: Subacromial impingement. In Rockwood C, Masten E, editors: *The shoulder*, Philadelphia, 1998, Saunders.
32. Masten E, Thomas S, Rockwood C: Glenohumeral instability. In Rockwood C, Masten E, editors: *The shoulder*, Philadelphia, 1998, Saunders.
33. McAnaster GM, Getz BA: Pathophysiology of anterior shoulder instability, *J Ath Train* 35(3):268, 2000.
34. Mendoza F, Main K: Peripheral nerve injuries of the shoulder in the athlete. In Hershman EB, editor: *Neurovascular injuries. Clinics in sports medicine*, vol 9, no 2, Philadelphia, 1995, Saunders.
35. Mendoza F et al: Principles of shoulder rehabilitation in the athlete. In Nicholas JA, Hershman EB, editors: *The upper extremity in sports medicine*, St Louis, 1995, Mosby.
36. Meyers JB, Lephart SM: The role of the sensorimotor system in the athletic shoulder, *J Ath Train* 35(3):351, 2000.
37. Myers J: Conservative management of shoulder impingement syndrome in the athletic population, *J Sport Rehabil* 8(3):230, 1999.
38. Norris T: History and physical examination of the shoulder. In Nicholas JA, Hershman EB, editors: *The upper extremity in sports medicine*, St Louis, 1995, Mosby.
39. O'Brien S et al: The anatomy and histology of the inferior glenohumeral ligament complex of the shoulder, *Am J Sports Med* 18(5):449, 1990.
40. Placan DM, Turczany PJ, Guenin BA, Kegerreis S, Worrell TW: An objective measurement technique for posterior scapular displacement, *J Orthop Sports Phys Ther* 25(5):336, 1997.
41. Ragol JM, Ernst G, Perrin DJ: Open and closed kinetic chain exercises improve shoulder joint reposition sense equally in healthy subjects, *J Ath Train* 33(4):315, 1998.
42. Richardson AG: Thoracic outlet syndrome in athletes, *Sports Med* 18(2):361, 1999.
43. Rockwood CA, Williams GR, Young DC: Fractures of the clavicular joint. In Rockwood CA, Green TP, editors: *Fractures and dislocations in adults*, Philadelphia, 1996, Saunders.
44. Roffi M et al: Computed tomography of the shoulder in athletes with instability, *Am J Sports Med* 25(3):357, 1997.
45. Roskin J, Speer K, O'Leary A, Weitzel J: Prevention and management of shoulder injuries, *Athletic Therapy Today* 4(4):47, 1999.
46. Satterwhite VA: Evaluation and management of anterior shoulder instability, *J Ath Train* 35(3):327, 2000.
- 47. Sawa T: An alternate conservative treatment of dislocations and subluxations, *J Ath Train* 35(3):306, 1999.
48. Schneider R, Frentice W: Rehabilitation of shoulder, Frentice W: *Rehabilitation techniques in sports medicine*, 1999, WCB/McGraw-Hill.
49. Scovazzo ML et al: The painful shoulder: diagnosis and treatment, *Am J Sports Med* 19(6):577, 1991.
50. Skyhar M, Warren R, Altchek D: *Impingement syndrome*, Nicholas JA, Hershman EB, editors: *The upper extremity in sports medicine*, St Louis, 1995, Mosby.
51. Stone J, Lucken J, Patten N: Closed chain stabilization of the glenohumeral joint, *J Ath Train* 35(3):309, 1999.
52. Taylor M, Frith S, Kegerreis S: The physical examination and clinical correlation, *J Sport Rehabil* 1(3):185, 1992.
53. Terry G et al: The function of the shoulder girdle, *Sports Med* 19(1):26, 1991.
54. Terry GC, Chopp TM: Functional anatomy of the shoulder, *J Ath Train* 35(3):248, 2000.
55. Thiel JM, Boroy LT: Aquatic physiotherapy for the shoulder, *J Ath Train* 35(3):381, 2000.
56. Voight ML, Thomson BC: The role of the shoulder in the prevention of shoulder injuries, *J Ath Train* 35(3):300, 1999.
57. Watson K: Impingement and rotator cuff pathology. In Hershman EB, editors: *The upper extremity in sports medicine*, 1995, Mosby.
58. Weldon PJ III, Richardson AE: Upper extremity overuse swimming: a discussion of swimmer's shoulder, *Sports Med* 20(3):423, 2001.
59. Wilk KE, Arrigo CA, Andrews JR: Current concepts: structures of the glenohumeral joint, *Orthopedics* 25(6):364, 1997.
60. Williams GR, Kelley M: Management of acute traumatic injuries in the athlete, *J Ath Train* 35(3):303, 1999.
61. Wolin PV, Tabor J: Rotator cuff impingement and overuse, *Physical Sports Med* 25(6):381, 1997.
62. Yanai T, Hay IG, Miller GE: Shoulder injury in competitive swimming: a method to identify and prevent injury, *Exerc* 32(1):21, 2000.
63. Zheng N, Fleisig G, Andrews J: Biomechanical analysis of the shoulder during throwing, *Athletic Therapy Today* 4(4):47, 1999.

ANNOTATED BIBLIOGRAPHY

- Andrews J, Will R: *The athlete's shoulder*, New York, 1995, McGraw-Hill.
- This text concentrates on both conservative and surgical management of shoulder injuries that occur specifically in the athletic population.
- Cailliet R: *Shoulder pain*, ed 3, Philadelphia, 1999, Mosby.
- This text provides excellent coverage of the pathophysiology and treatment of shoulder pain syndromes.
- Hartley A: *Practical joint assessment: a sports medicine approach*, 1991, Mosby.
- This concise manual of joint assessment includes detailed information on the shoulder.

Evaluation of Shoulder Instability Braces

Mark DeCarlo, Kathy Malone, Brad Gerig, and Mike Hunker

The comparative abilities of three types of shoulder orthoses to limit motion following isokinetic exercise were studied on 10 male subjects. Maximum active abduction, forward flexion, and external rotation were measured under a control and three braced conditions. Braced conditions included Sawa, Duke Wyre, and Shoulder Subluxation Inhibitor. Subjects performed 10 repetitions each of flexion/extension and abduction/adduction exercise at isokinetic speeds of 120 and 180°/s. Data were analyzed using a paired *t*-test and ANOVA. Significant differences were found for each of the devices in pre/post goniometric measurements of forward shoulder flexion. Only the Sawa brace demonstrated significant pre/post change for shoulder abduction. No significant differences were detected in any of the devices for external rotation. A trainer who is selecting a motion-limiting shoulder device for an athlete returning to competition following injury should consider the "loosening" effect that may occur during activity as well as the desire for overhead motion.

An athlete is most vulnerable to suffering an anterior dislocation when the arm is abducted and externally rotated. Forced horizontal extension or a posterior blow to the shoulder with the arm in this position can take the arm past its physiological limits and dislodge the humeral head from the glenoid fossa.

Shoulder stabilization in athletics has included a variety of taping and strapping techniques and, more recently, the introduction of several braces. Whether utilized prior to or following surgical intervention or in place of surgery, shoulder braces may allow athletes with anterior glenohumeral instability to participate in sport. Although a variety of devices are available on the market, practitioners generally choose from a few commonly used and well-known shoulder braces.

Shoulder braces are used to limit the motion of the glenohumeral joint, thereby preventing the arm from achieving a position that might lead to subluxation or dislocation should a direct or indirect outside force be applied. For the glenohumeral joint, the position at which the ligaments and capsule are potentially compromised is the position of maximum tightness (abduction and external rotation) known as the "close-packed position" (1). As with other protective devices, a shoulder brace that is prescribed for an injured athlete returning to competition must allow safe and effective participation without placing opposing players at risk, and game officials

The authors are with the Methodist Sports Medicine Center/Thomas A. Brady Clinic, 1815 N. Capitol Ave., Suite 401, Indianapolis, IN 46202. Address correspondence to Kathy Malone.

with athletes. Any device utilized by sports medicine professionals to return an athlete to competition should protect the injured area without allowing further injury. However, the device should not unnecessarily prevent the athlete from performing safe movements.

Each of the three braces studied limited motion in the sagittal and frontal plane. Due to its ability to maintain preset limitations in the frontal plane (limiting abduction) while at the same time allowing movement in the sagittal plane (permitting forward flexion), the SSI may be the most appropriate brace for the athlete desiring some degree of overhead arm motion. For example, the SSI brace may be more appropriate for returning a wide receiver to football activities than a brace which restricts overhead motion entirely. The SSI has the added benefit of a hard shell covering to protect against posterior blows received in football. A Sawa or Duke Wyre brace may be a more suitable choice for a football lineman or ice hockey player, for example, who is not as concerned with overhead arm motion.

Further studies should evaluate shoulder braces following actual sports participation rather than controlled isokinetic exercise, measure specific endpoints of motion in braces (including horizontal extension), use injured athletes as subjects, and test other braces currently in use.

References

1. Magee, D.J. *Orthopedic Physical Assessment*. Philadelphia: Saunders, 1987.
2. McGlynn, F.J., and Caspari, R.B. Arthroscopic findings in the subluxating shoulder. *Clin. Orthop. Rel. Res.* 183:173-178, 1984.
3. Sawa, T.M. An alternate conservative management of shoulder dislocations and subluxations. *J. Athl. Train.* 27:366-369, 1992.
4. Turkel, S.J., M.W. Panio, J.L. Marshall, and F.G. Girgis. Stabilizing mechanisms preventing anterior dislocation of the glenohumeral joint. *J. Bone Joint Surg.* 63A:1202-1217, 1981.
5. Wirth, M.A., and C.A. Rockwood. Pathology and pathogenesis of major disorders of shoulder motion and stability. In *The Shoulder: A Balance of Mobility and Stability*. F.A. Matsen, F.H. Fu, and R.J. Hawkins (Eds.). Rosemont, IL: American Academy of Orthopaedic Surgeons, 1992, pp. 280-304.

Acknowledgments

We would like to acknowledge Dee Mahoney, MS, ATC, Patri Hunker, MS, ATC, and Kecia Sell, PT, ATC, for their assistance with data collection and David Nelson of Methodist Hospital in Indianapolis for his assistance with statistical analysis.

We would also like to thank the individual brace companies (Brace International, C.D. Denison Appliance Corp., and Boston Brace International) for donating braces for use in this study.

No monetary benefit was received by the authors for this study.

JOURNAL OF ATHLETIC TRAINING

*(Formerly Athletic Training,
Journal of the National Athletic
Trainers' Association,
through Vol. 26, 1991)*



VOLUME 27

NUMBER 4

1992

THE NATIONAL

ATHLETIC

TRAINERS'

ASSOCIATION



JOURNAL OF ATHLETIC TRAINING

formerly, *Athletic Training, JNATA*

ARTICLES

Clinical Teaching Roles of Athletic Trainers Darryl T. Foster, MA, ATC David K. Leslie, PhD	298
Evaluation of Professional Preparation in Athletic Training by Employed, Entry-Level Athletic Trainers Thomas G. Weidner, PhD, ATC William J. Vincent, EdD	304
A National Survey of Athletic Trainer Roles and Responsibilities in the Allied Clinical Setting Katherine Maroum Duncan, MS, ATC Kenneth E. Wright, DA, ATC	311
Motivational Congruency and Discrepancy Between Certified Athletic Trainers and Noncertified Student Athletic Trainers in the State of Hawaii Baron P. Buxton, EdD, ATC Samuel V. Lankford, PhD Laurie S. Noda, BS, ATC	320
Motivational Congruency and Discrepancy of Hawaiian Athletic Trainers Baron P. Buxton, EdD, ATC Samuel V. Lankford, PhD Joe H. Gieck, EdD, RPT, ATC	326
Intercollegiate Ice Hockey Injuries: A Three-Year Analysis Lynthia M. McKnight, MEI, ATC Michael S. Ferrara, PhD, ATC Jolanta M. Czerwinska, MS	338
Financial Resources for Conducting Athletic Training Programs in the Collegiate and High School Settings James M. Rankin, PhD, ATC	344
Sports Care Information Dissemination—Brochures Add Variety and a Personal Touch B. J. Gessier, ATC	350
A Review of Overtraining Syndrome—Recognizing the Signs and Symptoms May Elack Johnson, PhD, ATC Steven M. Thiese, MS	352
A Comparison of Skin Interface Temperature Response Between the ProHeat™ Instant Reusable Hot Pack and the Standard Hydrocollator Steam Pack Donald Tomaszewski, MS, ATC Michael J. Dandoroh, BS, ATC James Manning, PhD, ATC	355
Convenient Method for Carrying Insurance and Medical Information on Road Trips William R. Cabbage, Jr, BS, ATC	360
Test-Retest Reliability of Reciprocal Isokinetic Knee Extension and Flexion Peak Torque Measurements Robert W. McClary, MS, ATC J. C. Andersen, PhD, ATC, PT	362
An Alternate Conservative Management of Shoulder Dislocations and Subluxations Thomas M. Sawa, BSc, DC, FCCSS(c)	366

DEPARTMENTS

Editorial	293
Letters to the Editor	294
CEU Credit Quiz	336
Call for Abstracts	370
Abstracts	372
Current Literature	375
Book Review	376
New Products	377
Authors' Guide	379
Cumulative Index 1992.....	380

An Alternate Conservative Management of Shoulder Dislocations and Subluxations

Thomas M. Sawa, BSc, DC, FCCSS

ABSTRACT: *This paper presents clinical observations/results of the application of an alternate method to traditional conservative management of subluxations and dislocations of the glenohumeral joint on major junior hockey players. The proposed program involves three stages: 1) rest and nutrition, 2) interferential current and faradic muscle stimulation, and 3) a traditional progressive-resistance weight-training program in conjunction with a specially designed orthosis. Current scientific theory on soft tissue healing and repair is reviewed as the backdrop to the proposed regimen. The resulting 100% success rate is compared to the success rate of conventional conservative therapeutic programs. The orthosis is a potentially useful therapeutic device permitting safe ranges of shoulder movement during the healing process, but scientific investigation is needed to determine the precise effect of the orthosis within the proposed therapy program.*

Therapeutic management of dislocations and subluxations of the glenohumeral joint presents special problems for the athletic trainer. In 1975, Lipscomb (14) reported a recurrence rate of dislocation/subluxation of the glenohumeral joint of 83% to 90% in athletes under 20 years of age; a more recent study reported a recurrence rate of 90% to 95% in a similar population (5). It is estimated that athletic activity accounts for nearly 70% of all dislocations/subluxations to the shoulder complex (26).

From a therapist's perspective, a success rate of 5% to 17% (those that do not reoccur) is undesirable, and perhaps is indicative of shortcomings in traditional con-

servative therapeutic management and methodology. This paper will present an alternative conservative management of dislocations and subluxations in the glenohumeral joint.

The recurrence rate is actually accounted for by the anatomical structure of the shoulder itself. Not only is the relation of the size and orientation of the fossa problematic, but "[s]tability of the shoulder depends on the soft tissues . . . that surround the shoulder. Once soft tissue becomes lax, instability of the shoulder is an understandable sequela . . . (26)."

Jobes (12) felt that joint mobilization is integral to restoring normal range of motion and that "disuse itself has the effect of increasing the rate of metabolism of the unused structure." Further, "[l]igaments and tendons become thicker with stress [and] their intermolecular binding becomes stronger. The opposite effects occur with lack of stress. The rate at which this occurs seems to be related to the metabolic rate of the structure involved (4)." Unfortunately, both the conservative and surgical methods of treatment involve various measures of immobilization, and the period of immobilization is directly related to the period of rehabilitation.

Current research also has made available other data relevant to tissue rehabilitation. Well worth consideration in the clinical setting are: the therapeutic importance of deep circulation, how capillary beds empty without joint movement, and the importance of fibre recruitment and effusion reduction (6,18,19,23-25). The problem for athletic trainers is how to coordinate this information with the apparent paradox that both rest and mobilization are indicated modes of therapy.

Population Sampled

Eleven Major League amateur hockey players between 15 and 20 years of age comprised the study sample (see Table). For all participants (except participant #3), the therapy regimen was the same as that

described below, the only variable being the duration of the treatment program, which was determined by the nature of the injury in each individual case.

The shortest duration of therapy was a period of 3 weeks, and the longest 7 weeks. At the time of initial evaluation, four subjects had had only one occurrence. The remaining seven had suffered more than one dislocation or subluxation.

Four athletes required surgical repair. All nine of the subjects who wore the orthosis had no recurrence, and only one of these patients did not receive any therapy. One subject (participant #3) received neither the therapy nor the brace. He was referred directly to an orthopaedic specialist, subsequently received surgical correction, and underwent traditional postoperative therapy. Another subject (participant #8) underwent only the therapy program and did not wear the orthosis, but continued to play hockey.

Method and Materials

The therapy program was divided into three phases: 1) rest and nutrition, 2) strictly defined muscle stimulation program, and 3) a full weight-training regimen. The program was based on current knowledge of soft tissue repair and was employed in conjunction with a specially developed dynamic orthosis.

The orthotic device was used throughout all phases of therapy, because it permitted restricted shoulder movement and therefore enabled us to introduce active therapy earlier, even in time periods close to the actual occurrence of the trauma. The attachments and straps are designed specifically to enable various adjustments. By which the athletic trainer/therapist is able to restrict shoulder movement from 0° abduction (total immobilization) to full range of motion, 180° abduction.

As injury restrictions decline, the adjustable bindings enable the therapist to redefine the limits of movement and minimize the risk of premature movement.

Thomas Sawa is a post graduate lecturer at Sports Medicine Canadian Memorial Chiropractic College in Toronto, Canada.

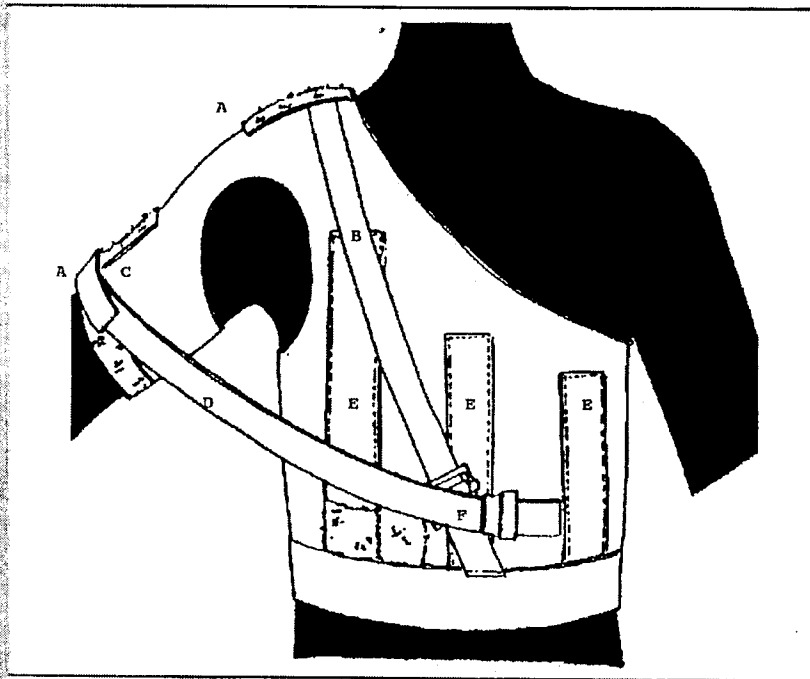

Fig 1.—Shoulder orthosis allows variable restriction of shoulder abduction. It is constructed of breathable, flexible materials to optimize fit and comfort. Labels on the illustration identify the following: A, Velcro Closures; B, Acromio-Clavicular Strap—used for A/C separations; C, Humeral Cuff; D, Glenohumeral Strap—for control abduction, adduction, flexion and extension; E, Extra Reinforcement—for fit and strength; and F, Buckle Closures.

the range of motion restricted by the nature of the trauma. This will serve to hasten movement to full external rotation and abduction while the shoulder is healing.

The orthotic device has essentially two functions: to stabilize and to restrict motion. Through its inherent elastic properties and the incorporation of contractile straps and bindings (Fig 1), the orthosis is able to mimic the natural holding elements of the glenohumeral joint. Additional strapping can be adjusted to restrict range(s) of motion in those areas requiring rehabilitation, allowing a normal range of motion in those areas that are not symptomatic.

Premodulated interferential current is used with levels beginning with a sedating stimulation mode (with a carrier frequency of 4080-4100 cps), gradually decreasing to motor stimulation (4000-4010 cps) (6,15). From a clinical perspective, the muscle tissue is being prepared for the more aggressive faradic stimulation to follow. By reducing inflammation and increasing circulation, interferential current therapy, in my opinion, enables the contractile elements to perform at their near-maximal levels (6,15). Similar findings were noted

by Kotz in a December 1977 lecture on electrical stimulation of skeletal muscles at Concordia University.

It is with faradic stimulation that the musculotendinous complex of specific muscles can be isolated and strengthened (6,15). The precise effect of faradic stimulation is to increase strength in specific muscle groups in order to provide joint stability through the recruitment of motor neurons. Faradic stimulation maximizes the restoration of elastic properties of the holding elements by encouraging the correct parallel configurational arrangement of the collagen fibres within the cellular matrix (3).

In order to defray the onset of lactic acid accumulation (fatigue), it is necessary to provide proper ratios of rest-to-work for muscle activity (approximately a 3:1 work to rest ratio). This allows muscular contraction at or near maximum levels during repetition, without inducing (lactic acid) fatigue (9,22).

The six main factors to be considered in order to optimize the effects of electrical stimulation are: 1) the energy system used for muscle contraction, 2) the duration of

current application, 3) the duration of rest between contractions, 4) the total number of applications and the length of time between them, 5) the type of current being used, and 6) current density (6,9,15,22).

Therapeutic Regimen

The subjects were informed of the necessity of proper nutrition, specifically because of the relation between work performance and the functional characteristics of water soluble vitamins (2,8,11). This facilitates work in therapeutic muscle stimulation by contributing to the energy production process within the cell.

The nature of the trauma sustained dictates the duration of rest and varies according to the type of therapy process to be implemented (ie, conservative versus postoperative). The rest period may vary from as little as a few days to as long as 6 weeks.

During the rest period, and in the absence of any neurovascular symptoms, it is beneficial to take advantage of neuromuscular integration—that is, the crossed extensor and lagged reciprocal extensor reflexes. Cuillo and Zarins (3) have suggested, and I would agree, that this will provide a training effect on the contralateral limb. In the program proposed here, therapeutic management is initiated by the application of interferential current.

The single most important clinical effect of interferential current stimulation is the role that it plays in muscle reeducation, specifically as the initiator of the recruitment of motor neurons. Interferential current stimulation is also effective in the areas of pain modulation and effusion control, promoting deep tissue circulation and minimizing fibrotic infiltration (4,7,13,17,27). As the degree of comfort increases with an overall increase in joint mobility, the frequency of interferential current application decreases. A typical interferential current therapy schedule would alternate 1 day of stimulation with 1 day of rest continually for approximately 3 weeks. Interferential current stimulation would be completely phased out by approximately the fifth week of therapy.

Faradic stimulation should begin by approximately the tenth day following the introduction of interferential current therapy. Again, the procedure is repeated on alternate days for approximately 3 to 4 weeks. Faradic stimulation is, in essence, analogous to a progressive-resistance weight-training program. The muscle is

prepared, at safe levels, to be able to endure a traditional weight-conditioning regimen. This begins with concentration on the external rotating musculature.

When full range of motion is restored, along with full joint play and flexibility with no pain being experienced, a progressive-resistance weight-training program is implemented. Therapy continues until the joint is completely rehabilitated. This includes approximate equal strength demonstrated by approximately a 10% difference as compared with the contralateral good limb, with equal flexibility, range of motion, and joint play. Clinical assessment of joint rehabilitation should take into consideration any anatomical and physiological restrictions as a result of surgical repair and demands that no pain be experienced.

Results

No participant in this study who wore the brace had a recurrence (see Table). The only athlete who did suffer recurrence, participant #8, underwent therapy but did not use the orthosis. Four of the participants eventually underwent corrective surgery; however, during the time period immediately preceding surgery, they wore the brace without incident. The following three case studies are presented here for illustrative purposes.

Case #2*

A 20-year-old hockey player dislocated his left shoulder while playing hockey. He reported several dislocations prior to medical assessment. While under care, he wore the orthosis, but did not undergo the

other therapeutic measures. He continued to wear the orthosis during active play without recurrence until the shoulder was repaired surgically. He continues to use the orthosis during active play (see Table).

Case #6*

A 16-year-old athlete dislocated his right shoulder by falling on his outstretched upper limb while playing hockey. After a closed reduction, the shoulder was immobilized, and the subject was told to rest for 6 weeks.

The shoulder dislocated again upon returning to activity. At that time he had the following symptoms: positive apprehension sign, reduced internal/external rotation, atrophy of external rotators on posterior shoulder, normal neurovascular status with no axillary nerve or brachial plexus involvement, and normal radiograph (growth plates were open). He started therapy, as previously outlined, with the orthosis, and has returned to normal activity with no recurrence to date (see Table).

Case #7*

A 17-year-old hockey player suffered an anterior-inferior dislocation to his right glenohumeral joint. He was hit from behind and fell on his right elbow. He underwent a closed-reduction sling immobilization and was told to rest for 3 to 5 weeks. Upon returning to play, his shoulder was subsequently dislocated, and it reduced spontaneously. He underwent the aforementioned therapeutic program, including the use of the orthosis. To date, there has been no recurrence (see Table).

Discussion

Researchers are confirming that joint rehabilitation may be achieved through the strengthening of the musculotendinous complex, which supports and controls shoulder dynamics. The strengthening of contractile tissue elements is thought to be achieved by proper fibre recruitment and the induction of proper collagen synthesis and alignment.

Soft tissue repair occurs through a complex series of biomechanical, cellular, and biochemical events. For example, it is at the molecular level that the dominant extracellular matrix components, collagen and proteoglycan, are altered in response to injury (1,8,16,21). The possibility that there is a relationship between the extracellular matrix and biomechanical demand should not be surprising.

Further, it would follow that soft tissue self-repair mechanisms, such as those involved in shoulder dislocations, are related to the biomechanical stresses simultaneously applied while healing processes occur. In order to obtain optimum healing, therefore, it would be advantageous to utilize the available joint mechanics. If it is true that biomechanical demand can enhance soft-tissue repair, then this would then be the moulding factor responsible for the quality of soft tissue repair.

Traditional therapy programs call for immobilization and rest. This is counterproductive to the desired clinical end, which is to strengthen the injured tissue structure. As Ciullo and Zarins observed, "immobilization causes weakening of the musculotendinous unit.... [W]hen activity

* Refers to case in the Table.

Conservative Management

Case	Age**	Frequency	Therapy	Brace	Recurrence	Surgery	Follow-up
1	18	1	4 weeks	yes	no	no	3 years
2*	20	>1	no	yes	no	yes	3 years
3	18	1	no	no	—	yes	2 years
4	19	1	3 weeks	yes	no	no	2 years
5	19	>1	3 weeks	yes	no	no	3 years
6*	15	>1	6 weeks	yes	no	yes	3 years
7*	17	1	4 weeks	yes	no	no	4 years
8	19	>1	3 weeks	no	yes	no	3 years
9	18	>1	5 weeks	yes	no	yes	4 years
10	17	>1	4 weeks	yes	no	no	2 years
11	17	>1	4 weeks	yes	no	no	2 years

* Case studies reported in text

** Age at initial assessment

is resumed, the musculotendinous unit is at risk, lacking contractility, viscoelasticity, and strength. *Rehabilitation can be hastened by early motion* (emphasis added) (3)."

The therapeutic program outlined above is intended to eliminate complications concomitant with traditional immobilization. In contrast to the 5% to 17% success rate of traditional therapy (5, 14), this program is producing a success rate of 100%. Of the subjects who wore the orthosis, none have experienced recurrent dislocation to date (see Table).

This therapy program enables the athletic trainer to mimic nature and implement a natural healing process. Just as electrical stimulation enhances the *biochemical* and cellular changes necessary for soft tissue repair, so does the orthosis act to enhance the necessary *biomechanical* stresses.

The proposed program may be considered a practical application of the results of researchers who have suggested that the biomechanical process is the initiator of soft tissue healing (1). Movement has the therapeutic value of initiating the healing process.

Notwithstanding the preliminary and clinical nature of these results, it is clear that the therapeutic program correlates highly with injury nonrecurrence, and that the orthosis permits a safe, controlled movement of a subluxated/dislocated shoulder. It might be the biomechanical nature of the limited mobility that the orthosis allows that enables rehabilitation to proceed at a more natural pace and accounts for the encouraging results observed thus far.

Presently, these results are merely clinical observations obtained strictly from clinical settings. Yet, it appears that the orthosis has intrinsic value. What remains to be resolved is the relationship between each of the phases of the program outlined in this paper and the orthosis. Determining the precise role that this orthosis has in the healing process can only be established through thorough scientific research.

References

1. Bishop PB. Proteoglycans—degenerative spondylosis. *J Manipulative Physiol Ther.* 1988;2:36-40.
2. Brozek J. Nutrition and behaviour. *Am J Clin Nutr.* 1957;5:332-343.
3. Ciullo J, Zarins B. Biomechanics of the musculotendinous unit: relation of athletic performance and injury. *Clin Sports Med.* March 1983; 2: 71-80.
4. Cooper RR. Alternatives during immobilization and regeneration of skeletal muscle in cats. *J Bone Joint Surg.* 1972; 54A: 919-953.
5. Crenshaw AH. *Campbell's Operative Orthopaedics.* Vol. 3, 7th ed. St. Louis, Mo: Mosby; 1987: 1788, 2163-2169, 2187-2202.
6. Cummings J. Electrical stimulation of healthy muscle and tissue repair. In: Nelson R, Currier D. *Clinical Electrotherapy.* Norwalk, Conn: Appleton and Lang Publications; 1987:81-93.
7. Eliot DH. The biomechanical properties of tendon in relation to muscular strength. *Ann Phys Med.* 1967; 9: 1-7.
8. Grandjean A. Vitamins, diet, and the athlete. *Clin Sports Med.* March 1983;2:106-107.
9. Greene H. Metabolic aspects of intermittent work with specific regard to ice hockey. *Can J Appl Sport Sci.* 1979;4:29-30.
10. Hoppenfeld S. *Physical Examination of the Spine and Extremities.* New York, NY: Appleton-Century-Crofts; 1976:1-34.
11. Jacobs I. Lactate concentration after short maximal exercise at various glycogen levels. *Acta Phys Scand.* 1981;111:465-469.
12. Jobs CM. Special properties of living tissue that effect the shoulder in athletes. *Clin Sports Med.* 1983;2:273.
13. Kiiskinen A, Hiekkinen E. Effect of prolonged physical training on the development of connective tissues in growing mice. *Proceedings of Second International Symposium on Exercise and Biochemistry.* 1973; 25. Abstract.
14. Lipscomb A. Treatment of recurrent anterior dislocation and subluxation of the glenohumeral joint in athletes. *Clin Orthop.* 1975;109:122-125.
15. Lloyd T, DeDomenico G, Straus G, Singer K. A review of the use of electromotor stimulation in human muscles. *Aust J Physiother.* 1987; 32: 81-93.
16. Madden JW. Wound healing: biological and clinical features. In: Sabiston DC, ed. *Textbook of Surgery.* Philadelphia, Pa: WB Saunders; 1972: 249-271.
17. McMaster PE. Tendon and muscle ruptures. *J Bone Joint Surg.* 1933; 15: 705-722.
18. Milner-Brown HS, Stern RB, Lee RG. Synchronization of human motor units, possible roles of exercise and supraspinal reflexes. *Electroencephalogr Clin Neurophysiol.* 1975; 38: 245-254.
19. Moritoni T, de Vries HA. Neural factors versus hypertrophy in the time course of muscle strength gain. *Am J Phys Med Rehabil.* 1979; 58: 115-130.
20. Moritoni T, Muro M, Kijima A, Gaffney FA, Parsons D. Electromechanical changes during electrically induced and maximal voluntary contractions. *Exp Neurol.* 1985; 88: 484-499.
21. Poole AR. Changes in the collagen and proteoglycan of articular cartilage in arthritis. *Rheumatology.* 1986; 10: 316-371.
22. Sawa TM. A biomechanical treatment of a patellar malalignment syndrome. *J Can Chiropractic Assoc.* 1982; 26: 69-70.
23. Selkowitz DM. Improvement in isometric strength of the quadriceps femoris muscle after training with electrical stimulation. *Phys Ther.* 1985; 65: 186-196.
24. Singer KP. The influence of unilateral electrical muscle stimulation on motor unit activity patterns in atrophic human quadriceps. *Aust J Physiother.* 1986; 32: 31-37.
25. Stanish WD, Valiant GA, Bonen A, Becastro A. The effect of immobilization and electrical stimulation on muscle glycogen and myofibrillar ATPase. *Can J Appl Sports Sci.* 1982; 7:2 67.
26. Straus M, Wrobel L, Neff R, Caddy G. The shrugged off shoulder: a comparison of patients with recurrent shoulder subluxations and dislocations. *Phys Sportsmed.* March 1983; 11: 3.
27. Viidik A. The effect of training on tensile strength of isolated rabbit tendons. *Scand J Plast Reconstr Surg.* 1967; 1: 141-147.



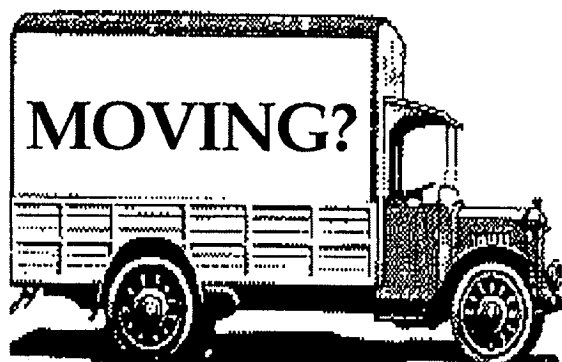

In order to receive your next copy of the *Journal of Athletic Training*, please notify us of your new address, as well as your old address, at least 30 days in advance of publication by writing to:
NATA, 2952 Stemmons Freeway,
Dallas, TX 75247, or
by calling (800) TRY-NATA.